The Humerus

Right Humerus: anterior



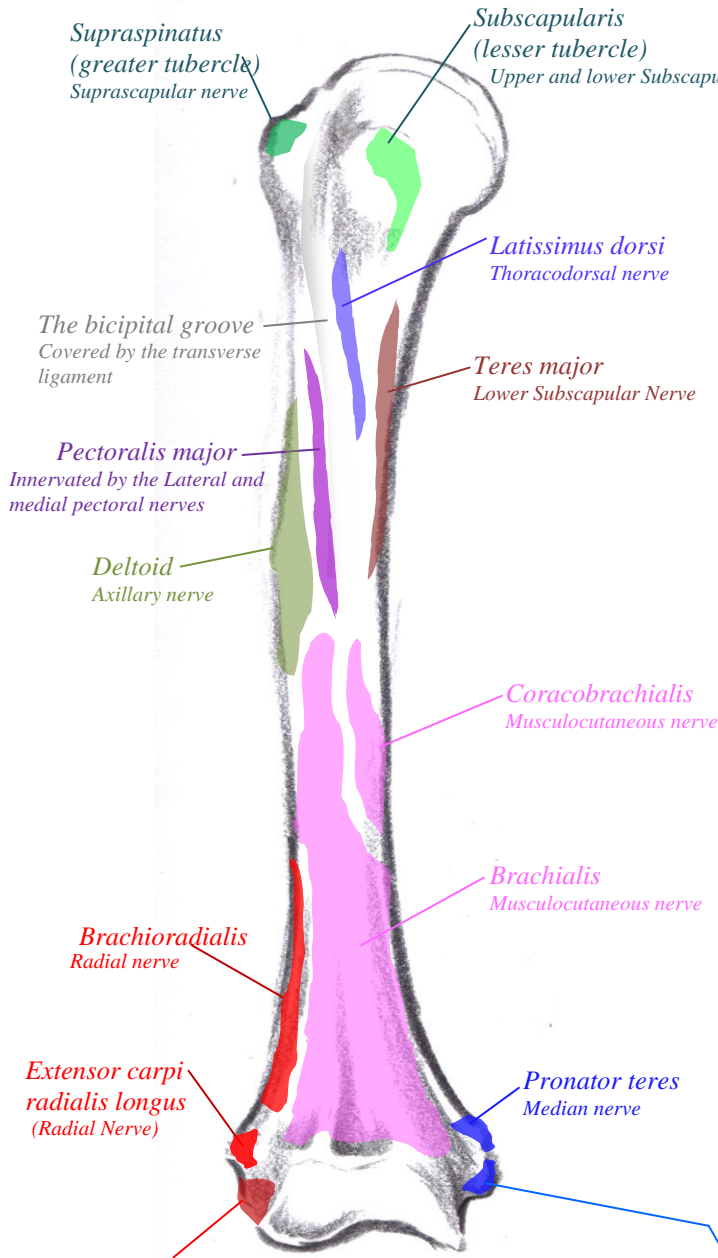

Common extensor origin:

- Extensor carpi radialis brevis (deep branch of the radial nerve)
- Extensor digitorum (posterior interosseous nerve)
- Extensor digiti minimi (posterior interosseous nerve)
- Extensor carpi ulnaris (posterior interosseous nerve)
-

Right Humerus: posterior



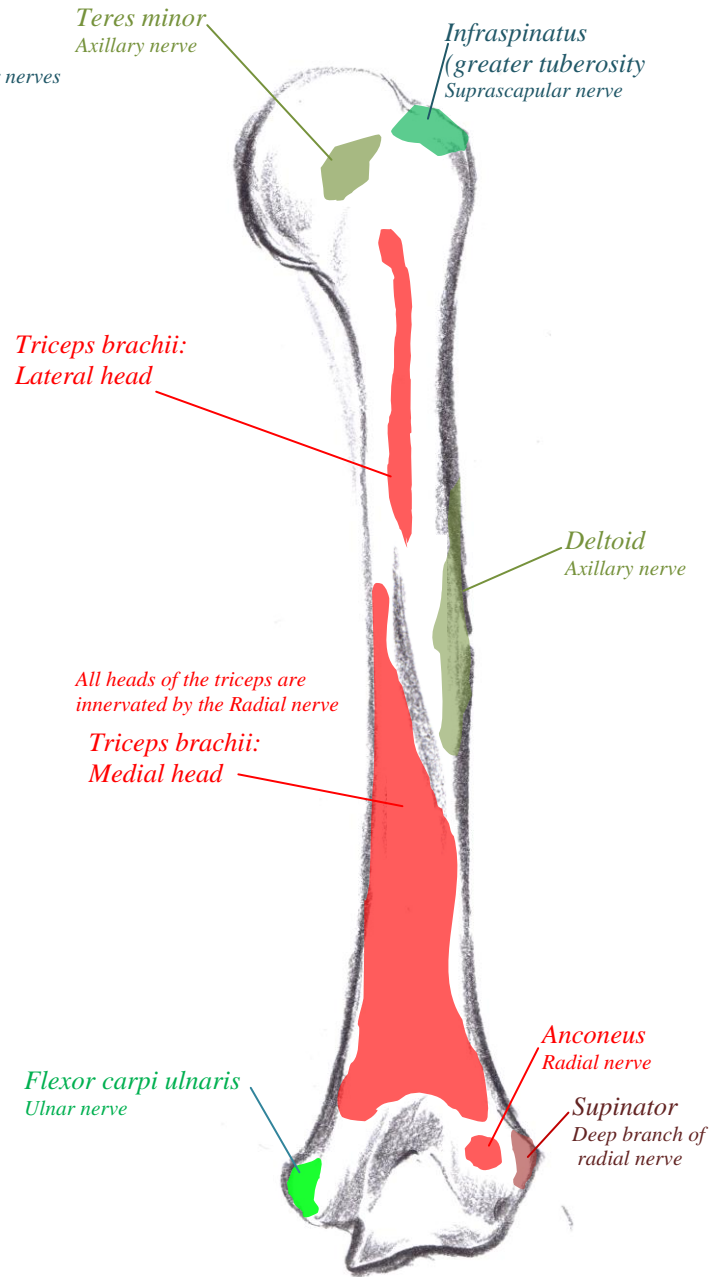

Common flexor origin:

- Flexor carpi radialis (Median nerve)
- Palmaris longus (Median nerve)
- Humeroulnar head of the FLEXOR DIGITORUM SUPERFICIALIS (Median nerve)
-